

FIG. 1

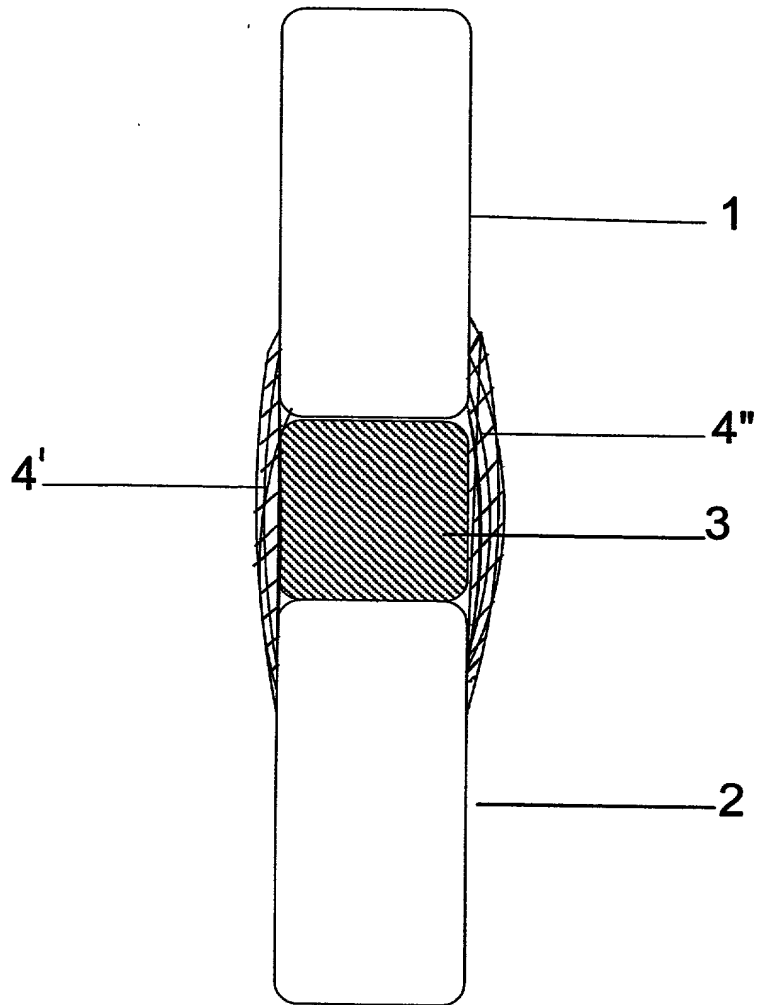

FIG. 1

FIG. 2

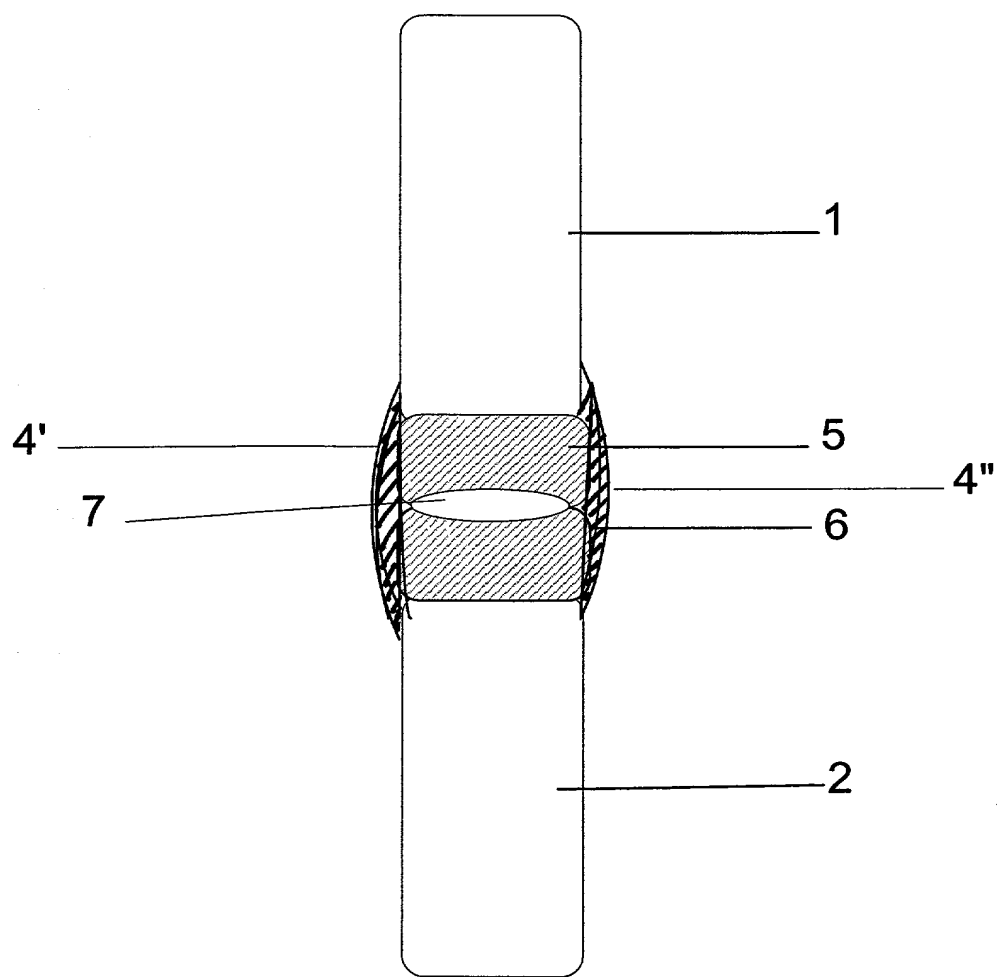

FIG. 2

FIG. 3. Both sizes of the scaffolds used in MCP joints.

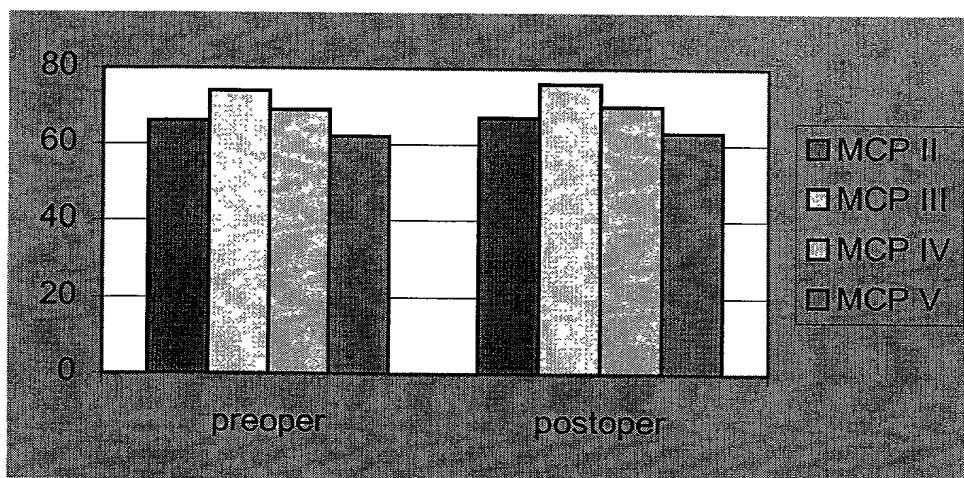

FIG. 4. Preoperative and postoperative mean active flexion.

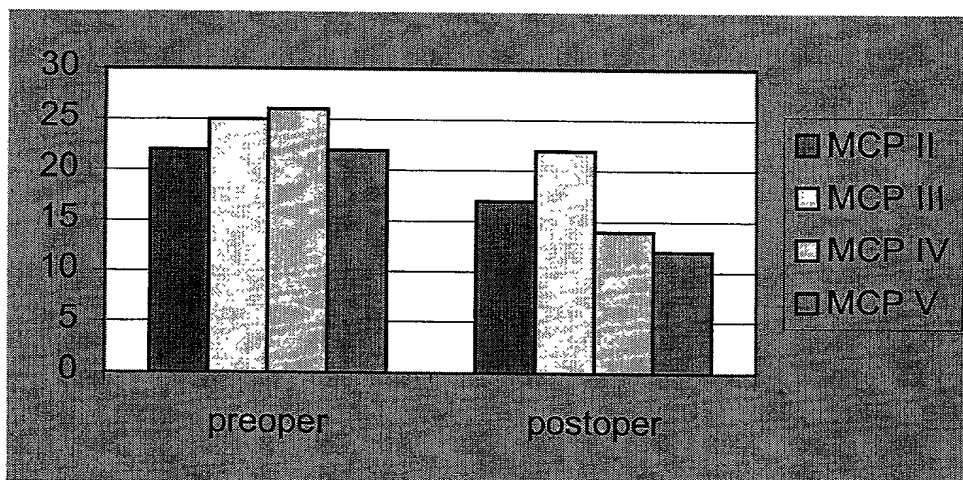

FIG. 5. Preoperative and postoperative mean active extension lag.

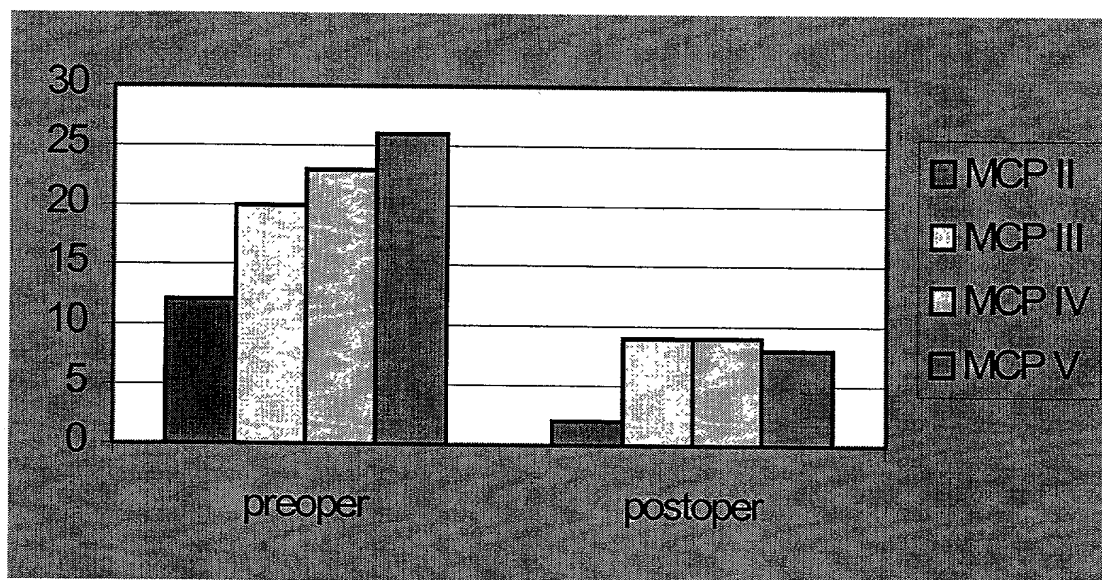

FIG. 6. Preoperative and postoperative mean ulnar deviation.

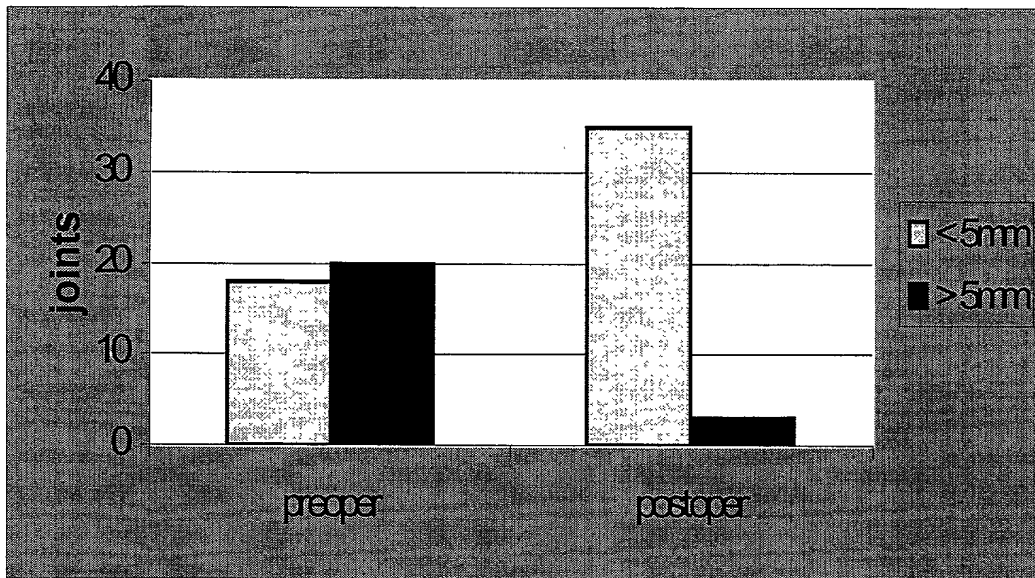

FIG. 7. Preoperative and postoperative mean volar subluxation.

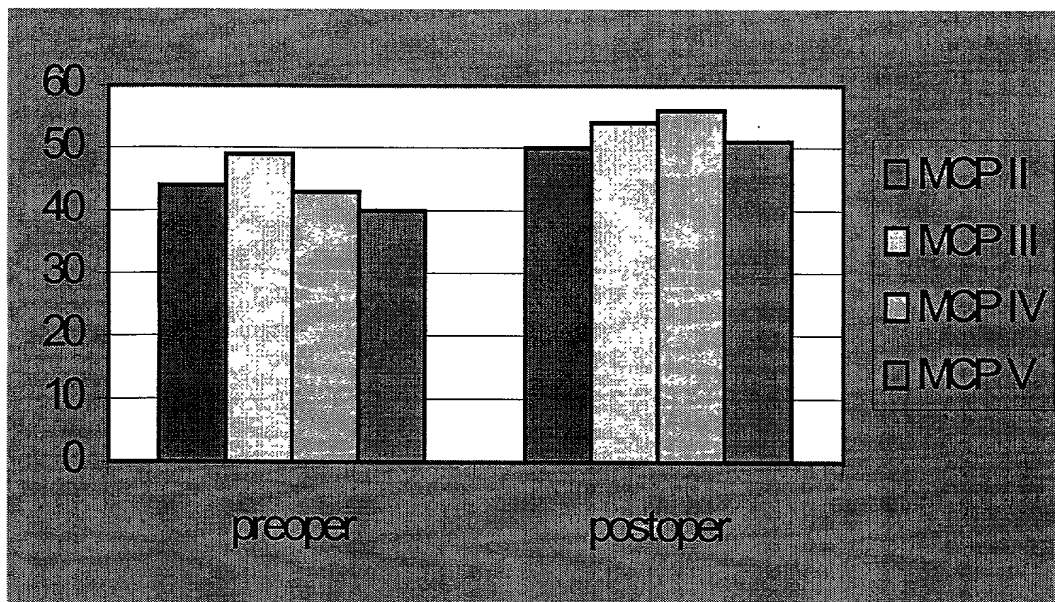

FIG. 8. Preoperative and postoperative range of motion.

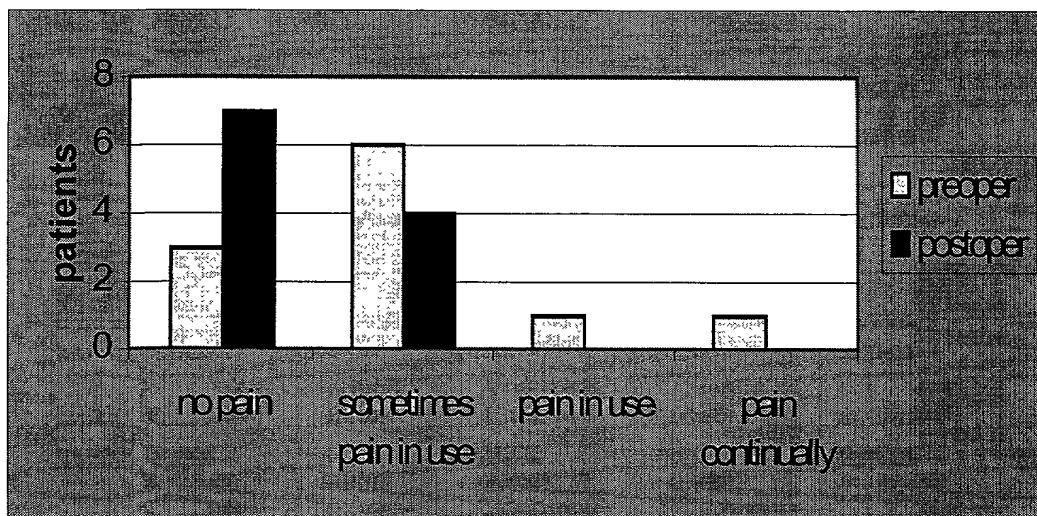

FIG. 9. Preoperative and postoperative pain of patients.